# Diffuse Leiomyomatosis of the Esophagus

ÖZOPAGUSUN DİFFÜZ LEOMYOMA TOZİSİ

## Dr.Şcnel YEDİYILDIZ\*, Dr.Mustafa PAÇ\*\*, Dr.Emel AKMAN\*\*\*, Dr.Yakup YÖNTEN\*, Dr.Atilla KARAKELLEOĞLU\*, Dr.Nasuhi E.AYDIN\*\*\*\*

Departments of "General Surgery and '"Pathology, Vakıf Gureba Hospital, Istanbul, TURKEY Departments of "Cardiovascular Surgery and ""Pathology, Atatürk University School of Medicine, Erzurum, TURKEY

### SUMMARY

A case of diffuse leiomyomatosis of the esophagus in a 54 year old female patient is presented. The lesion gave a very long period of discomfort to the patient (19 years) and was cured with surgical resection of the eso phagus along with proximal gastric segment. No associated pathology or familial clustering was observed in our case.

Key Words: Esophagus, Leiomyomatosis

Turk J Gastroenterohepatol 1993, 4:163-164

Leiomyomas are the most common benign tumors of the esophagus, and multiple lesions are rare. In a series of 838 reported cases of leiomyomas only 2.4% were multiple (1). Diffuse esophageal leiomyomatosis is much rarer, sometimes accompanying associated lesions or showing familial clustering (2-6). We report a case of diffuse leiomyomatosis which caused dysphagia for 19 years.

#### CASE REPORT

A 54 year old housewife was admitted to our hospital with a complaint of dysphagia for the last 19 years. She vomited food time to time. No family history of similar complaints were recorded. She had been formerly evaluated at several hospitals but she refused operation. Due to weight loss and increase in her complaints she was accepting a surgical intervention. Esophagograrn revealed a large and dilated, twisted esophagus, poor emptying besides a 6 cm stenotic segment over cardla. Esophagoscopy showed a large

Geliş Tarihi: 27.2.1992

Kabul Tarihi: 5.7.1992

Yazışma Adresi: Dr.**Mustafa** PAÇ İnönü **Üniversitesi** Tıp Fakültesi Kalp Damar Cerrahisi **Kliniği,** Malatya, **TURKEY** 

Turk J Gastroenterohepatol 1993, 4

#### OZET

64 yaşında bir kadında belirlenen diffüz özofagus leomyomatozis olgusu sunulmuştur. Hasta 19 yıldır şikayet sahibiydi. Cerrahi tedavi edilen hastada yandaş patoloji ve familial eğilim belirlenmedi.

Anahtar Kelimeler: Özofagus, Leomyomatozis

T Klin Gastroenterohepatoloji 1993, 4:163-164

dilated lumen. A biopsy taken during endoscopy was evaluated as smooth muscle proliferation. Operation was undertaken through the transhiatal route: Recetion of the thoracic part along with the abdominal portion of the esophagus and proximal stomach was performed. Reconstruction was accomplished by using stomach through esophageal bed. The patient had an uneventful postoperative course and was well one year after surgery without any complaint.

Pathology: The resected specimen measured 27 cm in length, weighted 1100 gm (Fig. 1). Distal portion was thickened up to 5 cm whereas mucosal nodularity was prominent in the proximal part. The cut surface of the lesions showed pallor a whorled appearance having pallor. Histologically the lesion consisted of nodules of smooth muscle fibers arranged in irregularly interlacing bundles without any mitotic activity (Fig. 2 and 3). The nodules were seen both in the proper muscle layer and musculahs mucosa.

## DISCUSSION

Leiomyoma of the esophagus is mostly solitary and diffuse leiomyomatosis is extremely rare (2). Fernandes et al describes a case and reviewed 14 patients ranging 17 to 74 years of age with similar lesions. This lesion occurs approximately twice In males than females (3). Familial cases in association with Al-

163

YENIYILDIZ ve Ark. DIFFUSE LEIOMYOMATOSIS OF THE ESOPHAGUS

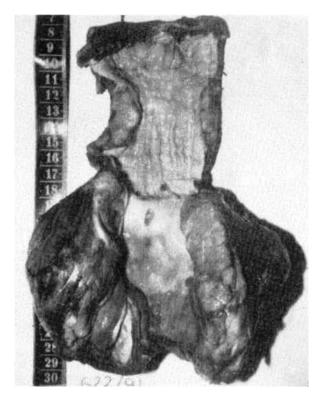

Fig. 1. Resected specimen showing the mucosal nodular appearance on the proximal segment and greatly thickened distal portion

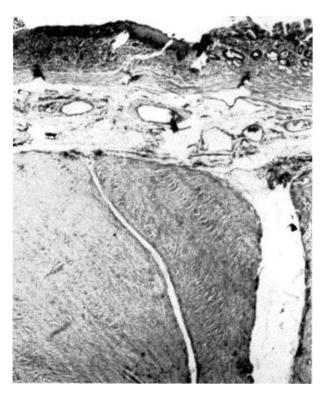

Fig. 2. Section through cardio-esophagial junction showing nodular o/owth beneath the submucosal layer (Hematoxylin and eosir;, x,<£)

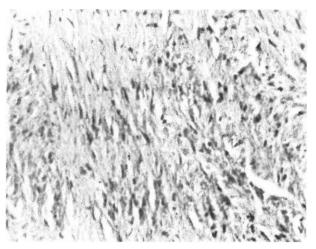

Fig. 3. High power view of the lesion showing spindle cells with smooth muscle features arranged in poorly defined bundles (Hematoxylin and eosin, x310)

port's syndrome (5) and also familial clustering with an autosomal dominant mode of inheritance associated with intestinal leiomyomas and neurofibromas along (Vith urticaria pigmentosa or systemic mast cell disorders has been reported (4). Our case did not show any familial clustering and associated lesions.

Dysphagia can be present for a considerable **pe**riod of time as was in our case. On the other hand cases may be without any symptom and found incidentally **(3)**.

Our case is in accord with previous reports that accept the diagnosis of diffuse leiomyomatosis when the involvement is widespread along the esophagus with some nodularity rather than diffuse thickening of the muscular wall (1,2).

#### REFERENCES

- Seremetis MG, Lyons WS, DeGuzman VC, Peabody JW Jr. Leiomyomatosis of the esophagus: an analysis of 838 cases. Cancer 1976; 38:2166-77.
- Kabuto T, Taniguchi K, Iwanaga T, Terasawa T, Tateishi R and Taniguchi H. Diffuse leiomyomatosis of the esophagus. Dig Dis Sci 1980; 25:388-91.
- 3. Heald J, Mousalli H and Hasleton PS. Diffuse leiomyomatosis of the esaphagus. Histopathology 1986; 10:755-9.
- 4 Marshall JB, Diaz-Arias AA, Bochna GS Vogele KA. Achalasia due to diffuse esophageal leiomyomatosis and inherited as an autosomal dominant disorder. Gastroenterology 1990; 98:1358-65.
- Heloury Y, Le Borgne J, Babut JM, David A, Guyot C, Fremont B, Le Neel JC. La leiomyomatose oesophagienne diffuse. Chir Pediatr 1990; 31:1-4.
- Femandes JP, Mascarenhas MJ, da Costa JC Correla JP. Diffuse leiomyomatosis of the esophagus: a case report and review of the literature. Am J Dig Dis 1975; 90:684-90.