Metatarsal Periosteal Reactions in Radiographs of the Diabetic Foot

DİABETİK AYAK FİLMLERİNDE METATARSAL PERİ OST REAKSİYON!ARI

Taner ÇAMSARI, Ass.Prof.MD* Mahmut KARAKUZU, MD* İlhanı! KOVANLIKAYA, Ass.Prof.MD**, Atilla DAMLACIK, MD**

- * Department ofInternal Medicine, Dokuz Eylül University Hospital,
- ** Department of Radiology, Dokuz Eylül University Hospital, İnciraltı, İzmir-TURKEY

SUMMARY

A radiological study of the metatarsal hones was performed in 113 asmpymtomatic diabetic feet without evidence of infections, fracture, or ulceration. They were compared with 113 non diabetic controls. All radiographs were reviewed independently by two radiologists without knowledge of clinical findings. Periosteal reactions were found in 28 diabetic patients (13 men) affected and more often in combination than individually. The mean age and duration of the diabetes in the diabetic patients with periosteal reactions was found to be significantly higher than in patients without periosteal reactions.

KeyWords: Diabetesmcllitus, Diabetic foot, Metatarsal periosteal reactions

Turk J Resc Med Sei 1991, 9:311-313

In classical conception, periosteal reaction, when evident in a radiograph of a diabetic foot is generally considered to indicate osteomyelitis. In

Geliş Tarihi: 28.11.1989 Kabul Tarihi: 23.1.1990

Yazışma Adresi: Ass.Prof.Dr.Taner ÇAMSARI Oyak Sitesi, 2/8. Sokak No: 4/14 Üçkuyular 35350 - İZMİR ÖZET

Ayaklarında enfeksiyon, kırık ve ülserasyon belirtisi olmayan 113 asemptomatik diyabetli hastada ve 113 kişiden oluşan diyabetli olmayan kontrol grubunda gerçekleştirilen bu çalışma ile diyabetes mellitus'lu hastalardaki metatarsal periosteal reaksiyonlar araştırılmıştır. Metatars grafilcri, hasta ve kontrol grubuna ait bilgileri olmayan iki ayrı radyolog tarafından birbirinden bağımsız olarak değerlendirilmiştir. 28 diyabetli hastada (13'ü erkek) periost reaksiyonu saptanmıştır. Kontrol grubunda ise ancak 4 hastada periost reaksiyonu gözlenmiştir (p< 0.001). İkinci, üçüncü ve dördüncü metatarsal kemiklerin en sıklıkla tutulduğu gözlenmiştir. Hasta grubunda, periost reaksivonu olanlarda ortalama vas ve divabetin süresi, periost reaksiyonu olmayanlara göre anlamlı düzeyde yüksek bulunmuştur. Bu sonuçlar diyabetli hastalada metatarsal periost reaksiyonlarının yaygın olduğunu ve her zaman osleomyelit, ülserasyon, kırık vb. nedenlere bağlı olmadığını ortaya koymaktadır.

Anahtar Kelimeler: Diyabetes mellitus, Diyabet ayağı, Metatarsal periost reaksiyonu

T Klin Araştırma 1991. 9:311-313

1988, Willams et al. (7) found that the prevalance of metatarsal periosteal reaction (MPR) is 22 percent in diabetic patients who do not have any other chinical findings besides osteomyelitis.

We reviewed a retetively large presentative group of diabetic patients without foot complaints and determined the prevalence of metatarsal periosteal reactions.

PATIENTS, METHODS, RESULTS

Radiographs of the feet were obtained of 113 diabetic patients (58 women and 55 men, 106 with type II diabetes and 7 with type I) attending our internal medicine outpatient department.

All the films were assessed for the presence of MPR by two different radiogolist who didn't know the clinical conditions. Radiographs which were interpreted differently by the two radiologists were excluded.

A control group, consisting of individuals metched for age and sex and whose fasting blood glucose levels were normal in at least two separate occasions and whose foot examinations were entirely normal, was compiled from healthy volunteers.

In addition, diabetic patients who have MPR in their radiographs were also assessed with computerised tomography scanning for confirmation.

Statistical analys was performed by X" and Mann Whitney U tests.

MPR was found in 28 diabetic patients (24.75) but only in three controls (3.5%) (p<0.001). Diabetic patients with MPR were compared with the other group of patients with out MPR from the point of view of mean age, duration of diabetes, type of diabetes, management, and male-female ratio. Duration of diabetes and mean age were higher in patients with MP than those without MPR (Tabic 1). The second, third, and the fourth metatarsals were affected most commonly and in combination with each other the MPR was on both sides of the shaft in 12 of the 28 of the 28 diabetic patiets. There was no significant difference between right and left foot (Table 2).

Table 1. Characteristics of Diabetic Patients

	Metatarsal Periosteal reactions							
Parameters	Presents	Absent	P					
Mean age	67 ±4.4	58 ± 7.1	<0.01					
Male female ratio	0.86	0.90	NS*					
Duation of diabetes (yes	aîj.8 ±5.1	9.1 ± 3.4	<0.					
Type (I) diabetes (%)	0	6	NS					
Type (II) diabetes (%)	100	94	NS					
Management								
Insulin (%)(12	11	NS					
O A D A** (%)	73	77	NS					
Only diet (%)	15	12	NS					

^{*} Non Significant

Table 2. The Dispersion of Metatarsal Periosteal Reactions in Radiographs of Patients' With Diabetic Feet and Control Group

	Right Foot				Left Foot								
Metatarsal	1	2	3	4	5 7	otal	1	2	3		4	5	Total
Bones													
Diabetic	0	5	10	7	1	23	1	4	8		13	1	27
Control		0	2	3	2	0	7	0	2	3	3	0	8

DISCUSSION

MPR has been observed in diabetes (5) and frequently in association with trophic ulcers (4) and neuropathic joint diseases (6) Either ct al. (2) reviewed foot radiographs in 162 diabetic patients with gangrene, with regards to the sklctal lesions and the arterial calcificados. They didn't mention MPR. Formation of new bone al the metatarsal periosteum, resulting from previous fracture has been reported in 'diabetes (3), but its nature seems quite different from the pattern of MPR described here.

The main purpose of this study was to determine the prevalence of MPR in diabetes; resulting from diabetes and not from other cause.

Our results are similar to Williams ct al's (7) findings. The real cause of MPR in diabetic patients is unknown. Vibration perception threshold at the big toe was found to be significantly higher in patients without MPR than those with MPR, by these investigators. Edema, hemorragia, pus and malignant cell infiltration may separate periosteum from its shaft and the result is reactive periosteal new bone formation. Periosteal reaction occurs in three basic types as solid, laminated and spiculled. All of them may be seen in both malignant and benign conditions. Periosteal reaction 1 mm or thicker usually indicates a benign condition (1). The majority of our cases showed MPR thicker than 1 mm and there were of solid type (Figure 1).

In conclusion, our results suggest that MPR's are common among diabetic and do not, of themselves, indicate, osteomyelitis. In order to elicidate the real pathogenesis of MPR, more detailed investigations including vibration perception threshold measurements and even hislohpalhological studies are necessary.

^{* *} Oral antidiabetic agent

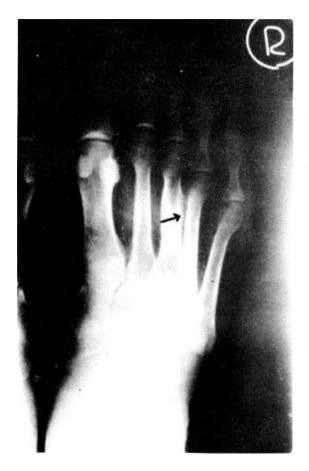

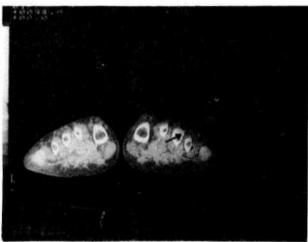

Figure 1. Radiograph and computerized tomography of right foot showing thick periosteal reactions along shaft of third metatarsal.

REFERENCES

- Greenfield GB: Radiology of Bone Disease. 4 th ed. Philadelphia: JB Lippincotto Company 1986, 521.
- Either F, Heitala SO, Steen L: Skeletal Lesions and arterial calcifications of the feet of diabetics. Acta Med Scand (supp) 1984, 687:47-54.
- Newman JII. Non-infective disease of the diabetic foot in: Connor II, Boulton AJM, Word JD eds. 'Die foot in diabetes. Chichester: Wiley 1987, pp.81-90
- Rubin E M . Periositiis associated with diabetic ulcer. J A m . Pediar Med . Accoc, 1969,59:154-5
- Staple TW: Radiography of the diabetic foot. In: I.cvin ME, O'neai LW, eds. The diabetic foot. St.Luis: CV Mosby 1983. 201-31.
- Ve Rlickov L, Dyankov L: Pcriostreaktionen bei diabetischen osteorthroppatien. Radiol Diagn Berl 12:107-13.
- William CE. Carey BM, Birtwell AJ, Wiles PG. Metatarsal periosteal reactions: a common non-specific finding in radiographs of the diabetic foot. Br Med J 1988, 297:1243-4.